

Volume 6, Issue 2, Page 374-378, 2023; Article no.AJCRS.103410



Hearing Loss and Language Delay in a Child with Goldenhar Syndrome: A Case Report with Literature Review

Mohamed Laachoubi ^{a*}, Bensimimou Salma^a, Youssef Oukessou^a, Sami Rouadi^a, Redallah Abada^a, Mohamed Roubal^a and Mohamed Mahtar^a

^a Otorhinolaryngology and Head and Neck Surgery Department, Faculty of Medicine and Pharmacy, IBN ROCHD University Hospital, Hassan II University, Casablanca, Morocco.

Authors' contributions

This work was carried out in collaboration among all authors. All authors read and approved the final manuscript.

Article Information

Open Peer Review History: This journal follows the Advanced Open Peer Review policy. Identity of the Reviewers, Editor(s) and additional Reviewers, peer review comments, different versions of the manuscript, comments of the editors, etc are available here: <u>https://www.sdiarticle5.com/review-history/103410</u>

Case Study

Received: 18/05/2023 Accepted: 21/07/2023 Published: 02/08/2023

ABSTRACT

Goldenhar syndrome is a rare congenital disorder that involves the first and second branchial arches. It manifests mainly with asymmetric incomplete facial development, ear malformations, epibulbar dermoids and/or coloboma, and vertebral anomalies. It is characterized by a wide spectrum of signs and symptoms. Systemic anomalies may be associated. The etiology is still unclear. Ear malformations and hearing loss are very common. Early identification of auricular abnormalities is crucial in order to prevent secondary language and cognitive developmental delays. The purpose of this case report is to describe the clinical presentation of Goldenhar syndrome in a 4-year-old female child who presented with language delay and to discuss the diagnosis and treatment of ear abnormalities and hearing loss.

^{*}Corresponding author: E-mail: med.laachoubi@gmail.com;

Asian J. Case Rep. Surg., vol. 6, no. 2, pp. 374-378, 2023

Keywords: Goldenhar syndrome; ear malformations; hearing loss.

1. INTRODUCTION

Goldenhar syndrome is a congenital disorder of craniofacial morphogenesis. It was originally identified by an ophthalmologist named Maurice Goldenhar in 1952 in a patient with a triad of mandibular hypoplasia, accessory tragi, and ocular dermoids. In 1963, Gorlin and al. added vertebral anomalies and called it facio-auriculovertebral syndrome. [1] It is a group of congenital deformities due to a defect in the first and second branchial arches, which give rise to the ear, face, and evelids [2,3]. The etiology is not entirely understood, but it has been hypothesized that the defective formation of the branchial arches may be due to an abnormal embryonic vascular supply or disruption to the mesoderm [4]. Clinically, patients present with unilateral asymmetric incomplete facial development, which may affect the maxillary bone, the mandible, ears, soft tissues, and nerves, along with vertebral anomalies [5].

The prevalence of Goldenhar syndrome ranges from 1:3500 to 1:5600 live births, with a male to female ratio of 3:2. It is more common among infants with congenital deafness, occurring at a rate of about 1:1000 live births [6,7].

Even though the majority of cases are sporadic, familial histories have been observed, suggesting autosomal or recessive inheritance. Some researchers suggested a multifactorial mode of inheritance where multiple genes interact, possibly in combination with environmental factors. Many risk factors have been proposed, such as the use of thalidomide, tamoxifen, retinoid acid, and cocaine during pregnancy, gestational diabetes, rubella, and influenza [8].

The present study reports the case of a 4-yearold child with Goldenhar syndrome who presented to our department with a main complaint of language delay. The aim is to discuss the diagnosis and treatment modalities of auricular anomalies and associated hearing loss.

2. CASE REPORT

A 4-year-old orphan female child, with no medical past history, presented to our department with the complaint of language delay. We have no information about the child's prenatal and birth circumstances or family medical history. The child had normal motor development. On clinical examination, there was facial asymmetry with hypoplasia of the left malar region, hypoplasia of the maxillary bone and the mandible, and a slight extension of the labial commissure to the left. Otoscopic There was no facial palsy. examination showed a grade 1 left microtia with preauricular tags and stenosis of the left external auditory canal. Ophthalmologic examination found a left limbal dermoid cyst along with a lower eyelid coloboma. Hypertelorism was present. An intraoral examination didn't show any oral lesions. the palate and the tongue, the buccal and labial mucosae appeared to be normal. A cranial nerve examination didn't reveal any abnormalities. A general examination didn't find any systemic diseases. We diagnosed the child with Goldenhar syndrome. The patient had a mild language delay. Her speech was not understandable. Hearing was assessed using auditory evoked potentials, and the child was found to have a left-sided hearing loss with a threshold of 40 dB. hearing Hearing was normal in the right ear. The patient was advised to use hearing aids and participate in speech therapy.

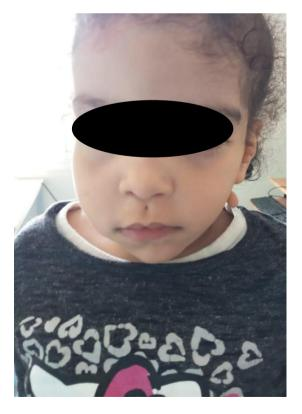

Fig. 1. Photograph showing the frontal view of the patient's face

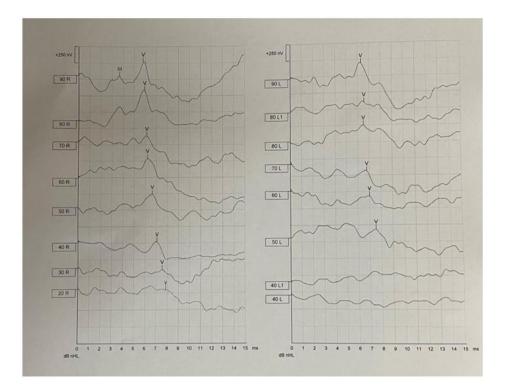

Fig. 2. Auditory evoked potentials of the patient

3. DISCUSSION

Goldenhar syndrome is an extremely rare condition. Symptoms and physical signs may vary greatly in range and severity from case to case. There are no specific criteria for diagnosis. Goldenhar syndrome is considered when two or more of the following anomalies are present: Hemifacial microsomia (including micrognathia), ear malformations (including microtia and accessory tragi), epibulbar dermoids and/or coloboma, and vertebral anomalies (fused or cervical hemivertebrae) [9]. It is unilateral in 85% of cases, with involvement from the right side to the left side in a ratio of 3:2. Our patient presented with auricular abnormalities associated with mandibular hypoplasia, which is consistent with the diagnostic criteria of Goldenhar syndrome. Other abnormalities may be associated, such as ophthalmic malformations, cardiovascular, central nervous system, and genitourinary malformations, and may sometimes worsen the prognosis. Mental retardation is found in 6.5% to 15% of cases. [10]. In the series of Rollnick et al. [11], 294 patients with Goldenhar syndrome were included; 22% of patients had cleft lip or palate, 5% had cardiac anomalies, and 34% had skeletal anomalies. However, in 52% of cases, there were no associated anomalies. In the cohort of Morrison et al. [12], eight patients out of 25 had cardiac anomalies. Furtado reported tracheal stenosis in one patient. Digillio et al. reported two patients with laryngomalacia. Our patient didn't have any of these associated abnormalities [13].

Auricular abnormalities may affect the external, middle, or inner ear. The external and middle ears are more commonly affected (90%) than the inner ear (70%). [11] A recent systematic review included 62 records with 5122 patients. 52–100% of patients had ear anomalies. Microtia, pre-auricular tags, and atresia of the external auditory canal are the most commonly reported external ear malformations. The most common middle ear malformations ossicular were anomalies, while the most reported inner ear abnormalities were oval window anomalies. cochlear anomalies, and anomalies of the semicircular canals [14].

Hearing loss in patients with GS is rarely assessed in the cases that have been documented in the literature. In the review of Rooijers et al., hearing loss was reported in 29 to 100% of patients, which included conductive hearing loss (11.1 to 97%), mixed hearing loss (4.5 to 44.4%), and sensorineural hearing loss (1 to 40%).

Early detection of ear and hearing anomalies is crucial, as timely diagnosis enables early intervention. which subsequently prevents secondary developmental disorders of speech and language as well as cognitive development. Patients with evident external ear malformations should be tested for hearing loss using ageappropriate audiology. Imaging tests might be indicated to evaluate associated middle or inner malformations and for pre-therapeutic ear assessment. [15] Surgical treatment, such as the placement of bone conduction devices, may improve hearing at the speech threshold. There is little information in the literature on the use of cochlear implants. [16] Since patients with no apparent external ear malformations may also suffer from hearing loss, it is recommended to evaluate audition in all patients with GS. The European guidelines recommend that all newborns with GS should undergo a neonatal hearing test. [17] If hearing loss is suspected, the infant should be referred to a specialized center for further evaluation. It is recommended to reassess hearing at the age of 24-30 months for all patients. Audiological interventions should start as early as possible in order to prevent developmental delays [17].

Treatment depends on the type of ear abnormality and the severity of hearing loss. Given the heterogeneity of auricular anomalies, a case-by-case approach is necessary. A wide range of surgical procedures could be used, such as cochlear implantation, anterior tympanotomy, ossiculoplasty, and others. Surgical treatment usually consists of the correction of ear malformations and the removal of preauricular tags. Hearing aids may be beneficial for patients with minor external malformations. The boneanchored hearing aid (BAHA) is an excellent option for severe bilateral microtia with atresia and conductive hearing loss [14].

4. CONCLUSION

Ear malformations and hearing loss are common in patients with Goldenhar syndrome. Hearing should be assessed in all children diagnosed with Goldenhar syndrome. Treatment depends on the type of ear and hearing anomalies. Early detection and intervention prevent secondary developmental language and cognitive disorders.

CONSENT

As per international standard or university standard, Parental written consent has been collected and preserved by the author(s).

ETHICAL APPROVAL

As per international standard or university standard written ethical approval has been collected and preserved by the author(s).

COMPETING INTERESTS

Authors have declared that no competing interests exist.

REFERENCES

- Goldenhar M. Associations malformatives de l'oeil et l'oreille, en particulier le syndrome dermoide epibulbaireappendices auriculaires-fistula auris congenita et ses relations avec la dysostose mandibulo-faciale. J Genet Hum. 1952;1:243–282.
- Lam CH. A theory on the embryogenesis of oculo-auriculo-vertebral (Goldenhar) syndrome. J Craniofac Surg. 2000; 11(6):547-52
- Monahan R, Seder K, Patel P, Alder M, Grud S, O'Gara M. Hemifacial microsomia. Etiology, diagnosis and treatment. J Am Dent Assoc. 2001;132(10):1402-8. DOI: 10.14219/iada.archive.2001.005
- Hartsfield JK. Review of the etiologic heterogeneity of the oculo-auriculovertebral spectrum (Hemifacial Microsomia). Orthod Craniofac Res. 2007; 10: 121-8.
- Anna EF, Lau GW, Marquezan M, de Souza Araújo MT, Polley JW, Figueroa AA. Combined maxillary and mandibular distraction osteogenesis in patients with hemifacial microsomia. Am J Orthod Dentofacial Orthop. 2015;147(5):566-77.
- 6. Goswami M, Bhushan U, Jangra B. Goldenhar Syndrome: A Case Report with Review. *International Journal of Clinical Pediatric Dentistry.* 2016;9(3):278–280
- 7. Senggen E, Laswed T, Meuwly JY, Maestre LA, Jaques B, Meuli R, et al. First and second branchial arch syndromes: multimodality approach. Pediatr Radiol 2011;41(4):549-61.
- Ferrari F, D'Orazio F, Patriarca L, Piccorossi A, Di Fabio S, Barile A, et al. A Female Case of Goldenhar Syndrome with Mandibular Hypoplasia and Aural Involvement. British Journal of Medicine & Medical Research. 2015;11:8

- Relhan V, Mittal S, Mahajan K, Garg VK. Goldenhar syndrome with rare clinical features. Indian J Paediatr Dermatol. 2017: 18(4):317-20
- 10. Salmon MA, Lindenbaum RH. Developmental Defects and Syndromes. London: HMM Publishers. 1978;40.
- Ferrari F, Orazio F, Patriarca L, Piccorossi A, Fabio S, Barile A, et al. A Female Case of Goldenhar Syndrome with Mandibular Hypoplasia and Aural Involvement. Br J Med Med Res 2016; 11(8): 1–5.
- 12. Gorlin RJ, Cohen Jr MM, Hennekam RCM. Syndromes of the head and neck 4th ed. Am J Med Genet. 2002; 113:312.
- 13. Schmitzer S, Burcel M, D_asc_alescu D, et al. Goldenhar Syndrome ophthalmologist's perspective. Rom J Ophthalmol. 2018; 62:96e104.
- 14. Rooijers W, Tio PAE, van der Schroeff MP, Padwa BL, Dunaway DJ, Forrest CR, Koudstaal MJ, Caron CJJM. Hearing

impairment and ear anomalies in craniofacial microsomia: A systematic review. Int. J. Oral Maxillofac. Surg. 2022; 51:1296–1304.

- Mandelbaum RS, Volpicelli EJ, Martins DB, 15. Park SH, Dubina E, Ishiyama A, Bradley JP, Lee JC. Evaluation of 4 outcomes measures in microtia treatment: exposures, infections. aesthetics. and psychosocial ramifications. Plast Reconstr Glob Open Surg 2017;5: e1460.
- Skarzynski H, Porowski M, Podskarbi-Fayette R. Treatment of otological features of the oculoauriculovertebral dysplasia (*Goldenhar syndrome*). Int J Pediatr Otorhinolaryngol. 2009; 73:915–21.
- 17. Renkema RW, the ERN CRANIO Working Group on Craniofacial Microsomia. European guideline craniofacial microsomia. J Craniofac Surg 2020;31 (Suppl 8):2385–484.

© 2023 Laachoubi et al.; This is an Open Access article distributed under the terms of the Creative Commons Attribution License (http://creativecommons.org/licenses/by/4.0), which permits unrestricted use, distribution, and reproduction in any medium, provided the original work is properly cited.

Peer-review history: The peer review history for this paper can be accessed here: https://www.sdiarticle5.com/review-history/103410