

Asian Journal of Case Reports in Surgery

Volume 7, Issue 1, Page 198-206, 2024; Article no.AJCRS.115778

Use of inj. Botox to the Abdominal Wall in Large Incisional Hernia Repair : A Local Experience in a Tertiary Hospital in Singapore

Irene Wen-Hui Tu^{a++}, Tirukonda Prasanna Sivanath^{a,b#}, Sulaiman Bin Yusof^{a,b†} and Ong Jianming Calvin^{a,b‡*}

^a Singapore Health Group (Sing Health), Singapore.
 ^b Changi General Hospital, Singapore.

Authors' contributions

This work was carried out in collaboration among all authors. All authors read and approved the final manuscript.

Article Information

Open Peer Review History:

This journal follows the Advanced Open Peer Review policy. Identity of the Reviewers, Editor(s) and additional Reviewers, peer review comments, different versions of the manuscript, comments of the editors, etc are available here: https://www.sdiarticle5.com/review-history/115778

Case Report

Received: 03/02/2024 Accepted: 07/04/2024 Published: 12/04/2024

ABSTRACT

Large incisional hernias are challenging to manage even with techniques like Component Separation (CS). Although chemical component separation with botulinum toxin A (BTA) prior to surgical repair has gained popularity over the years, it still remains poorly described in Southeast Asian literature. We share our local experience using BTA as an adjunct prior to CS in the repair of a large 8 x 15 cm incisional hernia. 3 weeks before surgical repair of his hernia, 300 IU of BTA was injected over 3 sites of the lateral abdominal wall (LAW) muscles bilaterally. The patient subsequently underwent elective surgery and was discharged well on post operative day 5. A CT

*Corresponding author: E-mail: DrCalvinOng@gmail.com;

Asian J. Case Rep. Surg., vol. 7, no. 1, pp. 198-206, 2024

⁺⁺ M.D.;

[#] MBBS, FRCR;

[†] MBBS, FRCS,

[‡] MBBS, FRCSEd and General Surgery Consultant;

scan was done at 3 month showing no recurrence and sustained lengthening of his LAW muscles. In conclusion, low dose BTA increases LAW muscle length, facilitates fascial closure without tension as well as increasing abdominal cavity volume hence promoting better physiological postoperative adaptation. Despite being a useful adjunct in the management of large incisional hernias, there is significant variation in the dosage, concentration and techniques in which BTA is administered, as well as the optimal duration for administration prior to surgery. Further studies would have to be performed to obtain a consensus as to the best practice for the use of BTA.

Keywords: Botulinum toxin A; chemical component separation; Large Incisional hernia; lateral abdominal wall.

1. INTRODUCTION

"Large incisional hernias are debilitating complications that are difficult to manage even with techniques such as Ramirez' components separation (CS) and Progressive Preoperative Pneumoperitoneum (PPP) which have been described in the literature for decades" [1,2,3]. "Incisional hernias occur at previous laparotomy incision sites as they are inherent areas of weakness that are susceptible to separation in the face of intra-abdominal pressures. The European Hernia Societv recommends consideration of component separation with or without posterior release for moderate- large complex hernias" [4]. CS techniques were first described by Ramirez et al to elongate LAW musculature and reduce tension for primary fascia closure. Apart from being technically challenging, CS is associated with complications such as surgical site infection, seroma, wound dehiscence and enterocutaneous fistula at the site of hernia repair [5].

Subsequently, in the 1990s, Ibarra-Hurtado et al [6] introduced chemical component separation, using BTA to paralyze and elongate the LAW musculature before surgical repair. Ibarra-Hurtado et al. demonstrated that BTA use allowed a mean of 5.25 cm reduction in fascial defect width at 4 weeks while Zielinski et al. from Mayo Clinic further reported BTA use to increase the closure rate of midline defect by 6% within 24h [7]. BTA use has also been safely described for fascial defects of 6 to18cm in size by several other authors [8-12], showing its benefit in complex abdominal wall reconstruction.

To our knowledge, despite the benefits of BTA, there is limited literature on its use in the management of large complex hernias in Singapore. One of the postulated reasons for this could be due to the significant variation in the dosage, concentration and anatomical landmarks in which BTA is administered, as well as the optimal duration for administration prior to surgery. As a result of this, BTA is still considered as off-label use in Singapore. As such, we would like to share our experience with BTA chemical component separation prior to surgery for a large incisional hernia.

2. CASE PRESENTATION

The patient is a 72- year- old male who was admitted for massive diverticular bleeding from the caecum, resulting in haemorrhagic shock requiring massive blood transfusions. He underwent angioembolization but had recurrent bleeding post embolization and became hemodynamically unstable again. He underwent emergency laparotomy, right hemicolectomy and temporary closure. He subsequently underwent a re-look laparotomy, ileocolic anastomosis and abdominal closure a day later. Post operatively, his stay was complicated by a contained anastomotic leak which was managed by percutaneous drainage and antibiotics. He also developed wound infection which was managed conservatively with wound packing. His anastomotic leak sealed eventually and he was discharged after a month. Five months after discharge, he was reviewed in clinic and found to have developed a large 8 x 15 cm incisional hernia above the level of the umbilicus. The large incisional hernia was limiting his daily activities and he was keen for surgical repair.

3. TECHNIQUE

Our interventional radiologist elected to use the technique described by Zendejas Et al [13]. 3 weeks prior to definitive surgery, 300 IU of BOTOX[®], mixed in 150 mL of sterile water, was equally distributed at three sites bilaterally along the anterior and mid axillary line as depicted in Fig 2. At each site an equal volume was injected just deep to the

Tu et al.; Asian J. Case Rep. Surg., vol. 7, no. 1, pp. 198-206, 2024; Article no.AJCRS.115778

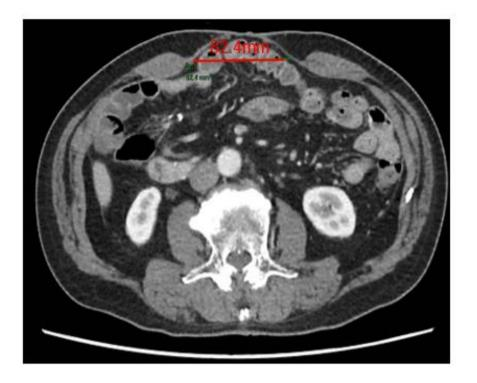

Fig. 1. CT showing 8 cm incisional hernia defect

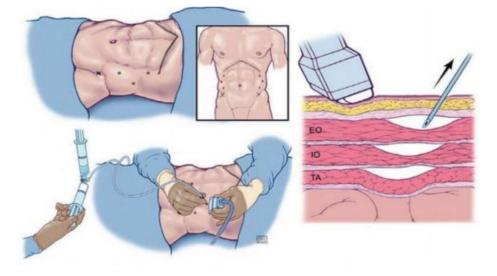

Fig. 2. Botox injection technique described by Zendejas et al [13]

external oblique, internal oblique, and transversus abdominis fascia. The patient did not develop any complications after the procedure.

Three weeks later, the patient underwent elective laparotomy, adhesiolysis and anterior component separation. The abdomen was entered via the midline and adhesiolysis was performed. A small bowel enterotomy occurred resulting in spillage of enteric contents. This was repaired immediately with interrupted absorbable sutures. The external oblique aponeurosis was then divided lateral to the linea semilunaris from above the costal margin to the anterior superior iliac spine to complete an anterior component separation. Closure was performed with interrupted PDS 2/2 sutures as the patient had fairly minimal subcutaneous tissue and complained of discomfort from his sutures after his previous laparotomy. Furthermore, PDS sutures last 6 to 7 month which is more than sufficient time for wound healing. No mesh was used as we were able to obtain primary tension free closure the of fascia after anterior component separation and also because of enteric spillage from the enterotomy. The overlying hernia sac and excess skin were trimmed before subcutaneous closure with Vicryl 2/0 and staples Drains were inserted to to skin the subcutaneous planes bilaterally to avoid seroma formation.

Post operatively, the patient recovered uneventfully. He did not develop any ileus, abdominal compartment syndrome or respiratory complications. By post operative day (POD) 2. he could ambulate 50 metres with minimal pain. He was placed on an abdominal binder while ambulating to help minimize pain. He was progressed to diet on POD 3. Immediate post operative pain control was initially managed with bilateral paravertebral On-Q pumps until POD 4, with only oral Oxynorm and Paracetamol thereafter. The patient was sent home with subcutaneous drains on POD 5 to avoid seroma formation.

On review in clinic on POD 12, both lateral subcutaneous drain outputs were minimal and both were removed. The midline wound had

healed well and staples were also removed. A repeat CT abdomen pelvis done at 3 months showed no early recurrence. The patient was followed up for 1 year with no recurrence on clinical examination.

4. DISCUSSION

The aim of pretreatment with BTA prior to surgical repair of large incisional hernias is to promote improved rates of primary fascial closure by decreasing hernia defect size and to healing allow for under tension-free circumstances [14]. BTA can also possibly avoid the need for CS, reduce recurrence, and avoid compartment abdominal syndrome post operatively.

"BTA is a protein with neurotoxin activity that is produced by Clostridium botulinum. It works at the neuromuscular junction by inhibiting the release of acetylcholine, thereby inducing flaccid paralysis. This muscle flaccidity results in LAW musculature lengthening by 3-4 cm on each side; and 6-8 cm in total. This suggests that a defect of 6-8 cm size would likely get the best benefit without for primarv closure component separation techniques" [15]. "The peak onset of action is approximately 2 weeks and can last up to 6 months" [16]. Commercial brands available locally in Singapore are BOTOX [®] and Dysport[®].

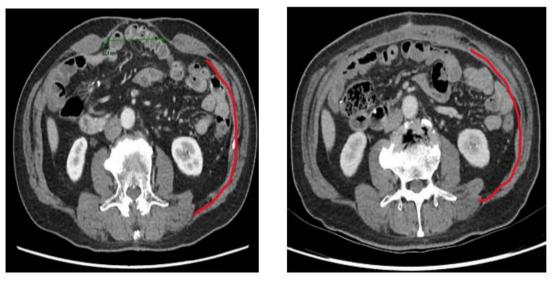

Fig. 3. Pre-operative and post operative CT comparisons showing persistent lengthening of LAW musculature and successful primary fascial closure after CS

DESPITE multiple papers being published about the use of BTA for abdominal wall reconstruction there is significant variation in the dosage used, technique of injection and duration before surgery. This is demonstrated in the paper

published by Timmer et al [18] which has been summarized as appendix 1.

Dosage wise, generally, either 500 units of Dysport® or 200-300 units of BOTOX ® is most commonly used. In terms of technique, Ibarra-Hurtado, Zielinski, Zandejas, Elstner and Hoffman [6,7,13,17,22], have described four different techniques but with one similar end result. They concluded that the administration should be at 3-5 locations bilaterally between the midclavicular to midaxillary line and should involve all 3 lavers of LAW. The pattern could be a straight line or in a triangle from costal margin to superior iliac fossa. As for the optimal pretreatment duration before surgery, most papers in general advocate a duration of 2-4 weeks post injection as the peak onset of action for BTA is approximately 2 weeks. In our patient, we used 300 IU of BOTOX®, mixed in 150 mL of sterile water, which was equally distributed at three sites bilaterally along the anterior and mid axillary line. At each site an equal volume was injected just deep to the external oblique, internal oblique, and transversus abdominis fascia. The patient was operated on 3 weeks later.

Reported complications of BTA injections include weak cough or sneeze, backache and dyspnoea authors suggested [19,20]. Some have decreasing the dose of BTA used to minimize said complications while others have suggested sparing one of the layers of the LAW complex. With the currently available data, it is not possible to assess an optimal dosage and technique. More data from randomized controlled trials e.g. by D Moszkowicz et al [21] and NCT04419844 will help to provide more answers as to the best practice involving BTA for abdominal wall reconstruction. However, despite the lack of high-quality data so far, it is fair to say that BOTOX pretreatment seems safe as there has not been any major complications reported so far. Our patient similarly did not complain of any symptoms or experience any complications after the was BOTOX ® administered.

5. CONCLUSION

The use of BTA in the repair of large incisional hernias is safe without major procedural complications. The technical aspects and treatment regimens for BTA differ substantially. Randomized trials and prospective studies are therefore needed for comparison of outcomes in future research.

CONSENT

As per international standards or university standards, patient(s) written consent has been collected and preserved by the author(s).

ETHICAL APPROVAL

As per international standards or university standards written ethical approval has been collected and preserved by the author(s).

ACKNOWLEDGEMENTS

We will like to thank Dr Sulaiman and Dr Prasanna Sivanth Tirukonda for their assistance in the care of this patient.

COMPETING INTERESTS

Authors have declared that no competing interests exist.

REFERENCES

- Ramirez OM, Ruas E, Dellon AL. Components separation method for closure of abdominal-wall defects: an anatomic and clinical study. Plast Reconstr Surg. 1990;86:519–26.
- DOI: 10.1097/00006534-199009000-00023
 Moreno IG. Chronic eventrations and large hernias; Preoperative treatment by progressive pneumoperitomeum;
- by progressive pneumoperitomeum; Original procedure. Surgery. 1947;22:945– 53.
- 3. Gillion JF, Sanders D, Miserez M, et al. The economic burden of incisional venetral hernia repair: a multicentric cost analysis. Hernia 2016;20:819-830.
- 4. Sanders DL, Pawlak MM, de Beaux AC. European Hernia Society incisional hernia guidelines. British Journal of Surgery. 2023; 110(3):343-.
- Reshma Brahmbhatt, Stacey A. Carter, Stephanie C. Hicks, David H. Berger, and Mike K. Liang. Identifying risk factors for surgical site complications after laparoscopic ventral hernia repair: Evaluation of the ventral hernia working group grading system. Surgical Infections. 2014;15:3: 187-193
- Ibarra-Hurtado TR, Nuño-Guzmán CM, Echeagaray-Herrera JE, Robles- Vélez E, de Jesús González-Jaime J. Use of botulinum toxin type a before abdominal wall hernia reconstruction. World J Surg. 2009;33:2553–6.

DOI: 10.1007/s00268-009-0203-3

 Zielinski MD, Goussous N, Schiller HJ, Jenkins D. Chemical components separation with botulinum toxin A: A novel technique to improve primary fascial closure rates of the open abdomen. Hernia. 2013;17:101–7.

DOI: 10.1007/s10029-012-0995-1

- Whitehead-Clarke Thomas, Windsor Alastair. The Use of Botulinum Toxin in Complex Hernia Surgery: Achieving a Sense of Closure. Frontiers in Surgery; 2021. DOI:10.3389/fsurg.2021.753889
- Rodriguez-Acevedo Ö, Elstner KE, Jacombs ASW, Read JW, Martins RT, Arduini F, et al. Preoperative Botulinum toxin A enabling defect closure and laparoscopic repair of complex ventral hernia. Surg Endosc. 2018;32:831–9. DOI: 10.1007/s00464-017-5750-3
- 10. Jacombs A, Elstner K, Rodriguez-Acevedo O, Read JW, Ho-Shon K, Wehrhahn M, et al. Seven years of preoperative BTA abdominal wall preparation and the Macquarie system for surgical management of complex ventral hernia. Hernia; 2021.

DOI: 10.1007/s10029-021-02428-2

- Yurtkap Y, van Rooijen MMJ, Roels S, Bosmans JML, Uyttebroek O, Lange JF, et al. Implementing preoperative Botulinum toxin A and progressive pneumoperitoneum through the use of an algorithm in giant ventral hernia repair. Hernia. 2021;25:389–98. DOI: 10.1007/s10029-020-02226-2
- Bueno-Lledó J, Carreño-Saenz O, Torregrosa-Gallud A, Pous-Serrano S. Preoperative botulinum toxin and progressive pneumoperitoneum in loss of domain hernias-our first 100 cases. Front Surg. 2020;7:3.

DOI: 10.3389/fsurg.2020.00003

 Zendejas B, Khasawneh MA, Srvantstyan B, Jenkins DH, Schiller HJ, Zielinski MD. Outcomes of chemical component paralysis using botulinum toxin for incisional hernia repairs. World J Surg. 2013;37:2830–7.

DOI: 10.1007/s00268-013-2211-6

 Soltanizadeh S, Helgstrand F, Jorgensen LN. Botulinum toxin a as an adjunct to abdominal wall reconstruction for incisional hernia. Plast Reconstr Surg Glob Open. 2017;5(6):e1358.
 DOI: 10.1097/GOX.00000000001358. Lien SC, Hu Y, Wollstein A, Franz MG, Patel SP, Kuzon WM, Urbanchek MG. Contraction of abdominal wall muscles influences size and occurrence of incisional hernia. Surgery. 2015;158:278– 88. Available:https://doi.org/10.1016/j.surg.201

5.01.023.
16. Dressler D. Clinical applications of botulinum toxin. Curr. Opin. Microbiol. 2012;15:325–336. DOI: 10.1016/j.mib.2012.05.012

- Elstner KE, Read JW, Rodriguez -Acevedo O, Ho-Shon K, Magnussen J, Ibrahim N. Preoperative progressive pneumoperitoneum complementing chemical component relaxation in complex ventral hernia repair. Surg Endosc. 2017; 31:1914–22. Available:https://doi.org/10.1007/s00464-016-5194-1
- A.S Timmer, J.J.M Claessen, J.J. Atema, MVH Rutten, R Hompes, MA Boermeester. A systematic review and meta-analysis of technical aspects and clinical outcomes of botulinum toxin prior to abdominal wall reconstruction. Hernia. 2021;25(6):1413– 1425. 2021

DOI: 10.1007/s10029-021-02499-1

- Farooque F, Jacombs AS, Roussos E, Read JW, Dardano AN, et al. Preoperative abdominal muscle elongation with botulinum toxin A for complex incisional ventral hernia repair. ANZ J Surg. 2016;86: 79–83.
- Rodriguez-Acevedo O, Elstner KE, Jacombs ASW, Read JW, Martins RT, et al. Preoperative botulinum toxin A enabling defect closure and laparoscopic repair of complex ventral hernia. Surg Endosc. 2018;32:831–9.
- D Moszkowicz, Y Renard, B Romain, J F Gillion, P Ortega-Deballon, G Passot British Journal of Surgery. 2022;109: Supplement_7:znac308.17. Available:https://doi.org/10.1093/bjs/znac3 08.175 P-077 Surgical treatment of large incisional hernia with Botulinum Toxin A injection: study protocol for a double blind randomized controlled trial.
- 22. Hoffman, Henry, Nowakowski, Deborah, Kirchhoff, Phillip. Chemical abdominal wall release using botulinum toxin A. A personal view. International Journal of Abdominal Wall and Hernia Surgery. 2022;5(1)30-35,

DOI: 10.4103/ijawhs.ijawhs_46_21

References	Mean defect width (cm)	Type BTA, units (IE)	injected (mL)	Injections (per side)	Muscles injected	Timing prior to surgery	Radiological guidance	Type repair		Mesh repair	Fascial closure	Follow-up (months)	Recurrence (%)
Blaha	8.5	Botox [®] , 200	30	n.r.	EO, IO, TA, RA	Intraoperative	None (direct visualization)	Open repair bilateral retrorectu release	hernia with s	100%	100%	n.r.	n.r.
Bueno-Lledó	16.1	Dysport [®] , 500	50	n.r.	TA	38 days	US + EMG	Open repair	hernia	100%	97%	34.5	8%
Bueno-Lledó	14.9	Dysport [®] , 500	50	5	ТА	34 days	US + EMG	Open repair	hernia	100%ª 100% ^b	100%ª 95% ^b	19.6 ^{a,b}	0% ^a 5% ^b
Catalan- Garza	13.9	Botox [®] , 300	150	3	EO, IO, TA	6 weeks	US	Open repair	hernia	n.r.	78%	24	11%
Chan	n.r.	Botox [®] , 200	n.r.	n.r.	EO, IO	30 days	US	extracorporeal minimally invasive		100%	100%	18.3	0%
Cháves- Tostado	14.6	Botox [®] , 100	n.r.	5	n.r.	40 days	EMG	Open repair	hernia	100%	78%	16	0%
Deerenberg	14.1	Botox [®] , 200 or 300	100 or 150	3	EO, IO, TA	4 weeks	US or CT	n.r.		97% ^a 96% ^b	92% ^a 81% ^b	14 ^a 29 ^b	9% ^a 12% ^b
Elstner	12.3	Botox [®] , 300ª	150	3	EO, IO, TA	1-4 weeks	US	Laparoscopic		100%	100%	19	0%
Elstner	11.4	Botox [®] , 200	100	3	EO, IO or EO, IO, TA	2–4 weeks	US	Laparoscopic		100%	100%	24	0%
Farooque	11.0	Botox [®] , 300	150	3	EO, IO, TA	2 weeks	US	Laparosco	opic	100%	n.r.	n.r.	n.r.
Hernández López	n.r.	Botox [®] , n.r.	n.r.	n.r.	n.r.	4 weeks	n.r.	Open repair	hernia	100%	100%	12	n.r.
Ibarra- Hurtado	13.9	Dysport [®] , 500	n.r.	5	n.r.	4 weeks	EMG	Open repair	hernia	n.r.	100%	9.1	0%
Ibarra- Hurtado	14.7	Dysport [®] , 500	5	5	EO, IO	4 weeks	US	Open repair	hernia	24%	100%	49	0%
Kohler	12.2	Not specified, 400	n.r.	n.r.	EO, IO, TA	26 days	US	Open repair	hernia	n.r.	n.r.	12	6%
Nielsen	12.1	Botox [®] , 300	60 or 150	3 or 5	EO, IO, TA	32 days	US	Open repair	hernia	100%	100%	1	n.r.

APPENDIX 1

Tu et al.; Asian J. Case Rep. Surg., vol. 7, no. 1, pp. 198-206, 2024; Article no.AJCRS.115778

Palmisano	11.2	Botox [®] , 200 or Xeomin [®] , 100	n.r.	n.r.	n.r.		4 weeks	US	Open repair	hernia	100%	100%	n.r.	2.6%
Tashkandi	16.0	Dysport [®] , 500	180	3	EO, TA	IO,	3–6 weeks	US	Open repair	hernia	54%	100%	n.r.	n.r.
Yurtkap	n.r.	Botox [®] , 300	150	3	EO, TA		45 days	US	Open repair	hernia	100%	82%	19.5	14%
Zendejas	n.r.	Botox [®] , 300	150	3	EO, TA	IO,	Range 0–19 ^b	US	Open repair laparosc repair (5	(45%) opic	100%ª 100% ^b	41%ª 36% ^b	15.6ª 18.4 ^b	9%ª 9% ^b
References	Mean defect width	Type BTA, units (IE)	Volume injected (mL)	Injections (per side)	Muscle injecte		Timing prior to surgery	Radiological guidance	Type rep		Mesh repair	Fascial closure	Follow-up (months)	Recurrence (%)
Blaha	8.5	Botox®, 200	30	n.r.	TA, R	4	Intraoperative	None (direct visualization)	Open repair	hernia	100%	100%	n.r.	n.r.
Bueno-Lledó	16.1	Dysport®, 500	50	n.r.	EO, TA	IO,	38 days	US + EMG	Open repair	hernia	100%	97%	34.5	8%
Bueno-Lledó	14.9	Dysport®, 500	50	5	EO, TA		34 days	US + EMG	Open repair	hernia	100%a 100%b	100%a 95%b	19.6a,b	0%a 5%b
Catalan- Garza	13.9	Botox®, 300	150	3	EO, TA	IO,	6 weeks	US	Open repair	hernia	n.r.	78%	24	11%
Chan	n.r.	Botox®, 200	n.r.	n.r.	EO, IC)	30 days	US	Totally extracorporeal minimally invasive		100%	100%	18.3	0%
Cháves- Tostado	14.6	Botox®, 100	n.r.	5	n.r.		40 days	EMG	Open repair	hernia		78%	16	0%
Deerenberg	14.1	Botox®, 200 or 300	100 or 150	3	EO, TA		4 weeks	US or CT	n.r.		97%a 96%b	92%a 81%b	14a 29b	9%a 12%b
Elstner	12.3	Botox®, 300a	150	3	EO, TA	IO,	1–4 weeks	US	Laparoso laparosc assisted		100%	100%	19	0%
Elstner	11.4	Botox®, 200	100	3		D or IO,	2–4 weeks	US	Laparoso laparosc assisted		100%	100%	24	0%
Farooque	11.0	Botox®, 300	150	3	EO, TA	IO,	2 weeks	US	Laparos		100%	n.r.	n.r.	n.r.
Hernández López	n.r.	Botox®, n.r.	n.r.	n.r.	n.r.		4 weeks	n.r.	Open repair	hernia	100%	100%	12	n.r.
Ibarra- Hurtado	13.9	Dysport®, 500	n.r.	5	n.r.		4 weeks	EMG	Open repair	hernia	n.r.	100%	9.1	0%
Ibarra-	14.7	Dysport®,	5	5	EO, IC)	4 weeks	US	Open	hernia	24%	100%	49	0%

Tu et al.; Asian J. Case Rep. Surg., vol. 7, no. 1, pp. 198-206, 2024; Article no.AJCRS.115778

Hurtado		500							repair					
Kohler	12.2	Not specified, 400	n.r.	n.r.	EO, TA	IO,	26 days	US	Open repair	hernia	n.r.	n.r.	12	6%
Nielsen	12.1	Botox®, 300	60 or 150	3 or 5	EO, TA	IO,	32 days	US	Open repair	hernia	100%	100%	1	n.r.
Palmisano	11.2	Botox®, 200 or Xeomin®, 100	n.r.	n.r.	n.r.		4 weeks	US	Open repair	hernia	100%	100%	n.r.	2.6%
Tashkandi	16.0	Dysport®, 500	180	3	EO, TA	IO,	3–6 weeks	US	Open repair	hernia	54%	100%	n.r.	n.r.
Yurtkap	n.r.	Botox®, 300	150	3	EO, TA	IO,	45 days	US	Open repair	hernia	100%	82%	19.5	14%
Zendejas	n.r.	Botox®, 300	150	3	EO, TA	IO,	Range 0–19b	US	Open repair laparosco repair (55		100%a 100%b	41%a 36%b	15.6a 18.4b	9%a 9%b

(r) retrospective, (p) prospective, RCT Randomized Controlled Trial, VIH Ventral Incisional Hernia, LOD Loss Of Domain, DCL Damage Control Laparotomy, n.r Not Reported, ACS Anterior Component separation, TAR transversus abdominis release.

^a Most patients received a total dose of 300 Botox[®] or equivalent dose of Dysport[®]

^b Due to logistical and patient clinical issues, nine patients (41%) had it a median of 6 days (range 1–19 days) prior to surgery, and 13 (59%) had it performed on the same day as surgery

^c Nine patients (50%) underwent BTA injections within 24 h of their open abdomen procedure. Timing in the other nine patients is not mentioned

© Copyright (2024): Author(s). The licensee is the journal publisher. This is an Open Access article distributed under the terms of the Creative Commons Attribution License (http://creativecommons.org/licenses/by/4.0), which permits unrestricted use, distribution, and reproduction in any medium, provided the original work is properly cited.

Peer-review history: The peer review history for this paper can be accessed here: https://www.sdiarticle5.com/review-history/115778